Nephrology

Relapsed focal segmental glomerulosclerosis and severe acute kidney injury after Oxford-AstraZeneca (AZ) COVID-19 vaccine

Yu-Ting Huang¹, Fu-Pang Chang², Szu-Chun Hung^{3,4}, Yi-Chun Wang^{3,4}

¹Department of Medical Education, Taipei Tzu Chi Hospital, Buddhist Tzu Chi Medical Foundation, New Taipei City, Taiwan

²Department of Pathology and Laboratory Medicine, Taipei Veterans General Hospital, Taipei, Taiwan

³Division of Nephrology, Taipei Tzu Chi Hospital, Buddhist Tzu Chi Medical Foundation, New Taipei City, Taiwan

⁴School of Medicine, Tzu Chi University, Hualien, Taiwan

Submitted: 22 July 2022; Accepted: 3 September 2022 Online publication: 7 November 2022

Arch Med Sci 2022; 18 (6): 1693–1695 DOI: https://doi.org/10.5114/aoms/153477 Copyright © 2022 Termedia & Banach

The Oxford-AstraZeneca (AZ) COVID-19 vaccine is a viral vector vaccine containing a modified, replication-deficient chimpanzee adenovirus ChAdOx1 [1]. The COVID-19 vaccine has been the most effective public health intervention in combating the current COVID-19 pandemic. Though the vaccine appears to be safe and is recommended even for patients with nephrotic syndrome, a few cases of relapsed nephrotic syndrome have been reported. Here we report a first case of relapsed focal segmental glomerulosclerosis (FSGS) and severe acute kidney injury (AKI) supported by renal replacement therapy after receiving the AZ COVID-19 vaccine.

A 54-year-old Asian male with history of asthma, gouty arthritis, thalassaemia, and dyslipidaemia was diagnosed with FSGS, which was confirmed by renal biopsy in April 2014. During initial diagnosis of fist FSGS, his serum creatinine was 2.3 mg/dl and his urine protein-to-creatinine ratio (UPCR) was 11.22. He did not take non-steroidal anti-inflammatory agents after biopsy. Viral infections such as HIV and illicit drug use such as heroin were excluded. He received prednisolone and cyclosporine for 12 months and was then changed to prednisolone and mycophenolic acid for 2 months. After treatment, serum creatinine was 1.5 g/dl and UPCR became undetectable. During a follow-up period of 5 years, his health status remained good without using immunosuppressive agents. Meanwhile, his serum creatinine gradually increased from 1.5 to 2.1 and UPCR was still undetectable.

This patient received 2 doses of AZ COVID-19 vaccine in August and September 2021. One month later, bilateral leg oedema, fatigue, and poor appetite were noted, and he presented to our outpatient department for help. Blood and urine examinations were done, revealing a blood urea nitrogen (BUN) of 96.9 mg/dl, creatinine of 9.60 mg/dl, and serum albumin level of 2.5 g/dl. UPCR was 23.0 g/g. Viral infections were excluded. His COVID PCR result was negative. Anti-glomerular basement membrane (GBM) antibodies, and the antineutrophil cytoplasmic antibodies (ANCA), namely anti-proteinase-3 (PR3), and anti-myeloperoxidase (MPO) were negative. The antinuclear antibodies, anti-SSA/SSB antibodies (antiRo/

Corresponding author:

Yi-Chun Wang PhD Division of Nephrology Taipei Tzu Chi Hospital Buddhist Tzu Chi Medical Foundation New Taipei, Taiwan E-mail: m92chung@gmail.com



Attribution-NonCommercial-ShareAlike 4.0 International (CC BY -NC -SA 4.0). License (http://creativecommons.org/licenses/by-nc-sa/4.0/)

Creative Commons licenses: This is an Open Access article distributed under the terms of the Creative Commons

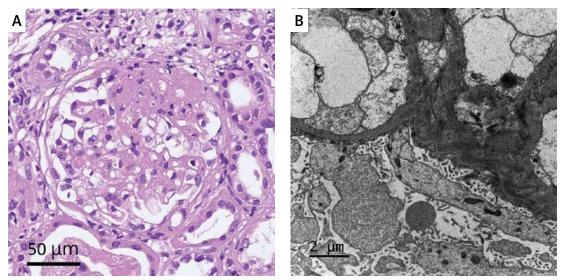

Figure 1. A – Light microscopy shows focal segmental glomerulosclerosis, tubulointerstitial nephritis over background, moderate arteriosclerosis, mild arteriolar hyalinosis, moderate interstitial fibrosis, and tubular atrophy. B – Electron microscopy shows focal segmental glomerulosclerosis and widespread effacement of glomerular epithelial cell foot processes

La Ab), anti-Scl 70 antibody, and anti-Sm and RNP antibody were all negative. A renal biopsy was performed (Figure 1). Light microscopy showed FSGS superimposed upon a background of tubulointerstitial nephritis, and moderate interstitial fibrosis, and tubular atrophy. Electron microscopy showed widespread effacement of glomerular epithelial cell foot processes. No evidence was found of an immune complex-mediated renal injury process. Compared with his previous renal biopsy 5 years prior, the degree of interstitial fibrosis and tubular atrophy increased from 10% of cortical parenchyma in the initial biopsy to 30% in the subsequent biopsy. The degree of total inflammation was minimal (less than 5%) in the initial biopsy, but more prominent tubulointerstitial inflammation (about 40%) was identified in the subsequent biopsy. Accompanied by the clinical manifestations of nephrotic syndrome, the ultrastuctural findings in glomerular capillary walls showed widespread effacement and microvillous transformation of podocyte foot processes. The above features suggest changes of podocytopathy, and the patient's FSGS can be classified as primary.

The patient received prednisolone after biopsy but experienced progressive dyspnoea, and his creatinine increased markedly to 16.42 mg/dl. Due to severe AKI, he received emergent haemodialysis. During a 2-month follow-up, his condition became stable after regular haemodialysis and prednisolone use. Laboratory examinations revealed a creatinine of 5.20 mg/dl and serum albumin level of 2.9 g/dl. UPCR was 10.31 g/g.

According to previous studies, the "vaccine" has been a potential trigger factor for dramatic immunologic response. Sporadic cases of de novo/relapse of nephrotic syndrome developing after influenza virus, hepatitis B, pneumococcus, meningococcal B, smallpox, measles, etc. have been reported [2]. To the best of our knowledge, few studies have reported cases that developed de novo/relapse nephrotic syndrome after the Janssen, Pfizer-BioNTech, and Moderna COVID-19 vaccines [3, 4]. As regards the Oxford-AstraZeneca vaccine, a case report [5] described a patient who developed de novo minimal change disease (MCD) with severe AKI 2 weeks after receiving the first dose. Another study [4] reported an MCD patient who had been in complete remission for 2 years but was then diagnosed with relapse of primary FSGS (tip-variant) 3 weeks after the Pfizer-BioN-Tech vaccine. However, the overall immunological impact of the Oxford-AstraZeneca (AZ) COVID-19 vaccine on the relapse of FSGS is still unknown.

This case report provides clinical information about a case of FSGS relapse with severe AKI injury after COVID-19 vaccination. Patients with glomerulonephritis should be advised about the risk of relapse before vaccination and clinicians need to consider follow-up renal function and proteinuria after vaccination.

Conflict of interest

The authors declare no conflict of interest.

References

1. Voysey M, Clemens SAC, Madhi SA, et al. Safety and efficacy of the ChAdOx1 nCoV-19 vaccine (AZD1222) against SARS-CoV-2: an interim analysis of four randomised controlled trials in Brazil, South Africa, and the UK. Lancet 2021; 397: 99-111.

- 2. Patel C, Shah HH. Vaccine-associated kidney diseases: a narrative review of the literature. Saudi J Kidney Dis Transpl 2019; 30: 1002-9.
- 3. Lim JH, Han MH, Kim YJ, et al. New-onset nephrotic syndrome after Janssen COVID-19 vaccination: a case report and literature review. J Korean Med Sci 2021; 36: e218.
- 4. Klomjit N, Alexander MP, Fervenza FC, et al. COVID-19 vaccination and glomerulonephritis. Kidney Int Rep 2021; 6: 2969-78.
- Leclerc S, Royal V, Lamarche C, et al. Minimal change disease with severe acute kidney injury following the Oxford-AstraZeneca COVID-19 vaccine: a case report. Am J Kidney Dis 2021; 78: 607-10.